

Primary Membranous Glomerulonephritis

Subjects: Medicine, General & Internal

Contributor: sadiq Maifata

The detection of phospholipase A2 receptor (PLA2R) and thrombospondin domain containing 7A THSD7A among primary membranous glomerulonephritis (MGN) patients transformed the diagnosis, treatment monitoring, and prognosis. Anti-PLA2R can be detected in 70–90% of primary MGN patients while anti-THSD7A in 2–3% of anti-PLA2R negative primary MGN patients depending on the technique used. Serum and urine samples are less invasive and non-invasive, respectively, and thus can detect the presence of anti-PLA2R and anti-THSD7A with higher sensitivity and specificity, which is significant in patient monitoring and prognosis. It is better than exposing patients to a frequent biopsy, which is an invasive procedure. Different techniques of detection of PLA2R and THSD7A in patients' urine and sera were reviewed to provide newer and alternative techniques. We proposed the use of biomarkers (PLA2R and THSD7A) in the diagnosis, treatment decision, and follow-up of patients with primary MGN.

Keywords: M-type phospholipase A2 ; thrombospondin type containing domain A7 ; retinol binding protein ; beta-2 microglobulin ; membranous glomerulonephritis ; neutral endopeptidase

1. Introduction

Membranous glomerulonephritis (MGN) is characterized by the deposit of the immune complex at the subepithelial region of the glomerular membrane and the formation of perpendicular projection similar to the glomerular basement membrane (GBM) found between podocyte cytoplasm and GBM ^[1]. The histological characteristics of MGN include GBM thickening, staining of the C3 complement along the periphery of glomerular capillaries, granular staining for immunoglobulin G subtype, and deposition of the immune complex at the subepithelium found exclusively in primary MGN ^[2].

Studies have shown that MGN is the most common cause of nephrotic syndrome among adults, consisting of up to 20% of cases among Hispanic and African Americans. Whites are the most affected, followed by Asians, Africans, and Hispanics ^{[3][4]}. MGN accounts for 1.5–9% of the nephrotic syndrome among children and 21–35% in adults. The disease is predominantly seen among adults aged 40–50 years, with a male to female ratio of (2:1)–(3:1) ^[5].

Idiopathic or primary MGN is the commonest type seen in about 75% of the patients with MGN while the remaining 25% manifest as a secondary disease to other conditions, mainly infection ^{[6][7][8][9]}.

It is very difficult to differentiate between primary and secondary MGN based on their clinical presentations and laboratory evaluations. Therefore, good leading history, clinical, and laboratory findings (including renal biopsy) are crucial in differentiating the two types of MGN ^[10]. Diagnosis of MGN is traditionally made through electron microscopy, light microscopy, and immunofluorescence techniques from renal biopsy ^[11].

There are a lot of attempts to use less invasive methods, like serum samples, or non-invasive methods, like urine samples, to make a diagnosis and monitor MGN patients immediately following the detection of anti-phospholipase A2 receptor (PLA₂R) and anti-thrombospondin domain containing 7A (THSD7A) in the serum of primary MGN patients. Despite these tremendous achievements, making a diagnosis using serum alone is still difficult due to the lack of a cut-off point value universally agreed on for diagnosis and follow-up. Moreover, certain forms of secondary diseases are associated with these biomarkers.

2. Pathogenesis

Immune complex formation in the subepithelial surface of the glomerular complex membrane is central to the formation of membranous glomerulonephritis ^[12]. Three major mechanisms have been proposed so far ^{[13][2]}.

The first hypothesis emphasizes on passive entrapment of preformed immune complex due to higher intraglomerular pressure and negatively charged capillary which force the protein across the glomerular capillary wall. An example is in

lupus nephritis [13][14].

The second hypothesis involves the localization of the circulating antigens in the subepithelial aspect of the glomerular basement membrane, as such, the antigen forms in-situ immune complex deposit with the antibodies. This is seen in hepatitis B [15][16], hepatitis C [17][18], *Helicobacter pylori* [19], and patients diagnosed with MGN [20][21].

The third mechanism focuses on the binding of autoantibodies to antigens, as well as to podocyte membrane, leading to immune complex deposition. Numerous studies were conducted to describe the pathogenesis of MGN, ranging from the Heymann rat model of 1959 where membranous glomerulonephritis was induced using Lewis rats with crude kidney extract [22]. The use of megalin in the 1980s by Kerjaschki and Farquhar showed oxygen radicals responsible for glomerular damage resulting in proteinuria [23]. No anti-megalin antibody was recorded to have been found in patients with MGN. Therefore, megalin cannot be associated with proteinuria in human [12][24].

3. The Biomarkers

Neutral endopeptidase (NEP) is the first human biomarker for MGN identified in early 2000s and is seen in patients with alloimmune neonatal MGN. This involves vertical transmission from a mother to her offspring following sensitization during previous pregnancy [25]. Therefore, it is very important to screen families with a history of membranous nephropathy as part of their antenatal care [25][26].

Beck et al. (2009) conducted a breakthrough study where a M-type phospholipase A2 receptor (PLA₂R) was detected as a biomarker for MGN using Western blot technique. More recently, another biomarker, thrombospondin domain containing 7A (THSD7A) was discovered to complement PLA₂R. This biomarker is detected in seronegative anti-PLA₂R primary MGN patients except for some rare conditions where anti-PLA₂R and anti-THSD7A can be detected [27][28]. Anti-THSD7A cannot be detected in a normal individual or patients with secondary MGN [29][30].

Anti-THSD7A occur in 2.5–5% of patients with idiopathic MGN and does not appear in secondary MGN. Except for few where both PLA₂R and THSD7A were found positive, THSD7A is only detected among those MGN patients who are PLA₂R negative [31][32].

3.1. Clinical Feature

Nephrotic range proteinuria is the commonest presentation among MGN patients. It occurs in 70–80% of patients associated with edema, hypoalbuminemia, and hyperlipidemia, while the remaining patients present with subnephrotic range proteinuria [3][4][33][34][35][36]. The renal function may be normal or slightly impaired at diagnosis. An abrupt change in renal functions may call for a prompt investigation to look for possible superimposed conditions like bilateral renal thrombosis, drug toxicity, and crescentic glomerulonephritis [37]. Other features include hematuria; hypertension is mostly not specific to idiopathic membranous nephropathy [38].

A study involved the administration of THSD7A-specific IgG to mice, thereby leading to massive proteinuria and histomorphological changes of MGN. The above findings showed that anti-THSD7A antibodies might interfere with the integrity of podocyte resulting in damage of cells and subsequently proteinuria [39].

Most of the patients presenting with subnephrotic proteinuria are asymptomatic and have a natural history different from those with nephrotic range proteinuria. About 40% will have spontaneous remission, needing just conservative management while the remaining 60% may develop nephrotic range proteinuria within 2 years of presentation, especially when the anti-PLA₂R antibody is still present [40][41]. The progression of the disease is four times accelerated, which becomes synonymous to those that presented with nephrotic syndrome ab initio [42]. This is another scenario in which anti-PLA₂R measurement may be important [5].

3.2. PLA₂R-Related Sarcoidosis and Hepatitis B Virus (HBV) Infection

Sarcoidosis is rarely seen in glomerular diseases. However, when it occurs, it is frequently associated with MGN [43][44]. The pathogenesis linking MGN to sarcoidosis remains unclear due to the inability to identify a target antigen or specific antibody linking the two diseases. Notably, while MGN resulted from an autoimmune reaction involving type-2 helper (Th2) cells, sarcoidosis is associated with type-1 helper (Th1) cells [45][46]. Stehle et al. (2015) demonstrated a high prevalence of anti-PLA₂R antibodies in the serum of MGN patients with sarcoidosis [44].

In addition to sarcoidosis, PLA₂R was detected in 64% hepatitis B virus (HBV) related MGN [47]. This may be due to co-localization of PLA₂R and HBsAg in HBV-related MGN due to chronic HBV infection [48][49].

3.3. THSD7A and Malignancy

Patients with anti-THSD7A were found to be at risk of reoccurrence after transplant [50]. It has been observed that the messenger RNA for THSD7A was detected in gall bladder carcinoma and not in the normal gall bladder [51]. Serum samples of 1276 patients with MGN were screened for anti-THSD7A. Forty of them tested positive for anti-THSD7A and 8 out of the 40 developed malignancy within an average follow-up period of 3 months. Thus, this finding denoted that THSD7A is associated with malignancy [52]. In another study involving 81 patients with breast cancer and 20 with colorectal cancer, THSD7A expression was detected by immunohistochemical stains in 100% and 97.5% of breast cancer and colorectal cancer, respectively [53].

3.4. Role of Biomarkers in Kidney Transplant

The discovery of PLA₂R does not only help in differentiating primary and secondary MGN but also helps in pre- and post-kidney transplantation by identifying those at risk of post-transplantation failure for intensive therapy and monitoring [54][55][56]. About 30–50% of primary MGN patients are at risk of reoccurrence following kidney transplant especially among those with very high anti-PLA₂R antibodies titer [57][58]. Anti-PLA₂R titer should be considered post-transplantation, even though the threshold of anti-PLA₂R level determining the reoccurrence is not clear [59] (Figure 1).

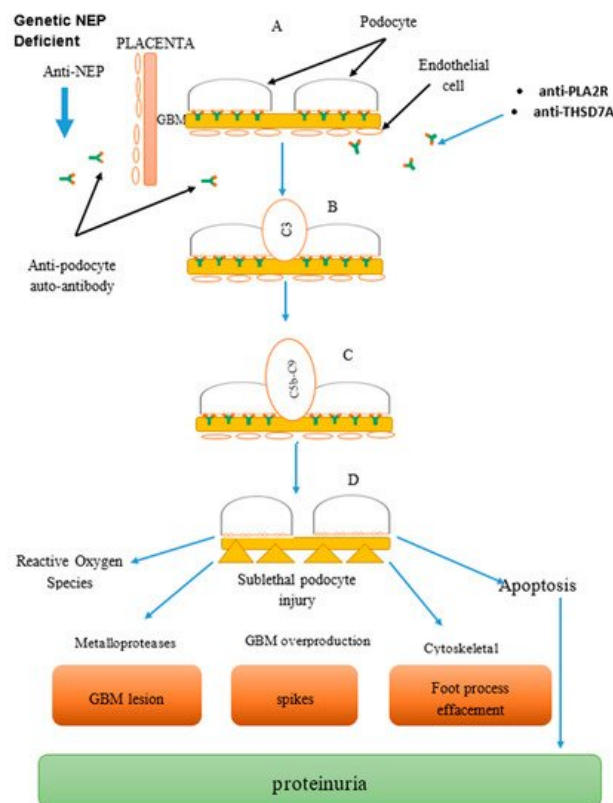

Figure 1. Combined image: Mechanism of anti-podocyte (anti-neutral endopeptidase (NEP), anti-phospholipase A2 receptor (PLA₂R), anti-thrombospondin domain containing 7A (THSD7A)) antibody-mediated disease in membranous glomerulonephritis (MGN), part of glomerular basement membrane (GBM). Formation of complexes: (A) Antigen–antibody reacts to form complexes at the podocyte. (B) Complement activation system via the classical and alternative pathway. (C) Formation of complement membrane attack complex leading to cell injury. (D) Podocyte injury leading to proteinuria and cell death.

References

1. Larsen, C.P.; Messias, N.C.; Silva, F.G.; Messias, E.; Walker, P.D. Determination of primary versus secondary membranous glomerulopathy utilizing phospholipase A2 receptor staining in renal biopsies. *Modern Pathol.* 2012, 26, 709–715.
2. Fogo, A.B.; Lusco, M.A.; Najafian, B. *AJKD atlas of renal pathology: Membranous nephropathy.* *Nephrol. Dial. Transplant.* 2011, 26, 3425–3426.
3. Salant, D.J. Membranous nephropathy. *Port. J. Nephrol. Hypert.* 2015, 33, 239–251.

4. Cattran, D.C.; Brenchley, P.E. Membranous nephropathy: Integrating basic science into improved clinical management. *Kidney Int.* 2017, 566–574.
5. Cattran, D.; Brenchley, P. Membranous nephropathy: Thinking through the therapeutic options. *Nephrol. Dial. Transpl.* 2017, 32, i22–i29.
6. Seitz-Polski, B.; Dolla, G.; Payre, C.; Girard, C.A.; Polidori, J.; Zorzi, K.; Birgy-Barelli, E.; Jullien, P.; Courivaud, C.; Krummel, T.; et al. Epitope Spreading of Autoantibody Response to PLA2R Associates with Poor Prognosis in Membranous Nephropathy. *J. Am. Soc. Nephrol.* 2016, 27, 1517–1533.
7. Feng, Z.; Wang, S.; Huang, Y.; Liang, X.; Shi, W.; Zhang, B. A follow-up analysis of positron emission tomography/computed tomography in detecting hidden malignancies at the time of diagnosis of membranous nephropathy. *Oncotarget* 2016, 7, 9645.
8. Zeng, C.H.; Chen, H.M.; Wang, R.S.; Chen, Y.; Zhang, S.H.; Liu, L.; Li, L.S.; Liu, Z.H. Etiology and Clinical Characteristics of Membranous Nephropathy in Chinese Patients. *Am. J. Kidney Dis.* 2008, 52, 691–698.
9. Lefaucheur, C.; Stengel, B.; Nochy, D.; Martel, P.; Hill, G.S.; Jacquot, C.; Rossert, J. Membranous nephropathy and cancer: Epidemiologic evidence and determinants of high-risk cancer association. *Kidney Int.* 2006, 70, 1510–1517.
10. KDIGO Clinical Practice Guideline for Glomerulonephritis. Available online: (accessed on 28 March 2014).
11. Mastroianni-Kirsztajn, G.; Hornig, N.; Schlumberger, W. Autoantibodies in renal diseases-clinical significance and recent developments in serological detection. *Front. Immunol.* 2015, 6, 1–6.
12. Ling, W.; Hao, T.; Chen, P.M.; Chan, C.K.; Chiang, W.C.; Chen, Y.M.; Wu, K.D. Science Direct Membranous nephropathy: A review on the pathogenesis, diagnosis, and treatment. *J. Formos. Med. Assoc.* 2015, 114, 102–111.
13. Shlomchik, M.J.; Madaio, M.P. The role of antibodies and B cells in the pathogenesis of lupus nephritis. *Springer Semin. Immunopathol.* 2003, 24, 363–375.
14. Wilcox, T.; Hirshkowitz, A. The role of B cells in Lupus pathogenesis. *Int. J. Biochem. Cell Biol.* 2010, 42, 543–550.
15. Bhimma, R.; Coovadia, H.M. Hepatitis B virus-associated nephropathy. *Am. J. Nephrol.* 2004, 24, 198–211.
16. Moon, J.Y.; Lee, S.H. Treatment of Hepatitis B Virus-Associated Membranous Nephropathy: Lamivudine Era versus Post-Lamivudine Era. *Korean J. Intern. Med.* 2012, 27, 394–396.
17. Sandri, A.M.; Elewa, U.; Poterucha, J.J.; Fervenza, F.C. Treatment of hepatitis C-mediated glomerular disease. *Nephron. Clin. Pract.* 2011, 119, 121–130.
18. Morales, J.M.; Kamar, N.; Rostaing, L. Hepatitis C and renal disease: Epidemiology, diagnosis, pathogenesis. *Hepat. C Ren. Dis. Hemodial. Transplant.* 2012, 176, 10–23.
19. Dede, F.; Ayli, D.; Gonul, I.; Yuksel, O.; Ozturk, R.; Yildiz, A.; Yenigun, E.; Piskinpasa, S.; Turgut, D.; Koc, E.; et al. The effect of *Helicobacter pylori* eradication on proteinuria in patients with primary glomerulonephritis. *Arch. Med. Sci.* 2015, 11, 764–769.
20. Lien, Y.H. Pathogenesis, diagnosis and management of paraneoplastic glomerulonephritis. *Nat. Rev. Nephrol.* 2011, 7, 85–95.
21. Beck, L.H.; Salant, D.J. Membranous nephropathy: Recent travels and new roads ahead. *Kidney Int.* 2010, 77, 765–770.
22. Heymann, W.; Hackel, D.B.; Harwood, S.; Wilson, S.G. Production of nephrotic syndrome in rats by Freund's adjuvants and rat kidney suspensions. *Proc. Soc. Exp. Biol. Med.* 1959, 100, 660–664.
23. Farquhar, M.G.; Saito, A.; Kerjaschki, D. The Heymann nephritis antigenic complex: Megalin (gp330) and RAP. *J. Am. Soc. Nephrol.* 1995, 6, 35–47.
24. Ronco, P.; Debiec, H. Pathophysiological advances in membranous nephropathy: Time for a shift in patient's care. *Lancet* 2015, 385, 1983–1992.
25. Hu, P.; Xuan, Q.; Hu, B.; Lu, L.; Qin, Y.H. Anti-neutral endopeptidase natriuretic peptides, disarrangement and proteinuria onset in membranous nephropathy. *Mol. Biol. Rep.* 2013, 40, 2963–2967.
26. Debiec, H.; Nauta, J.; Coulet, F.; van der, B.M.; Guignon, V.; Schurmans, T. Role of truncating mutations in MME gene in fetomaternal alloimmunisation and antenatal glomerulopathies. *Lancet* 2004, 364, 1252–1259.
27. Larsen, C.P.; Cossey, L.N.; Beck, L.H. THSD7A staining of membranous glomerulopathy in clinical practice reveals cases with dual autoantibody positivity. *Mod. Pathol.* 2016, 29, 421–426.
28. Gödel, M.; Grahammer, F.; Huber, T.B. Thrombospondin Type-1 Domain-Containing 7A in Idiopathic Membranous Nephropathy. *N. Engl. J. Med.* 2015, 372, 1073–1075.

29. Hofstra, J.M.; Beck, L.H.; Beck, D.M.; Wetzels, J.F.; Salant, D.J. Anti-phospholipase a2 receptor antibodies correlate with clinical status in idiopathic membranous nephropathy. *Clin. J. Am. Soc. Nephrol.* 2011, 6, 1286–1291.
30. Prunotto, M.; Carnevali, M.L.; Candiano, G.; Murtas, C.; Bruschi, M.; Corradini, E.; Trivelli, A.; Magnasco, A.; Petretto, A.; Santucci, L.; et al. Autoimmunity in membranous nephropathy targets aldose reductase and SOD2. *J. Am. Soc. Nephrol.* 2010, 21, 507–519.
31. Liu, L.Y.; Lin, M.; Lai, Z.; Jiang, J.; Huang, Y.; Jao, L. Motor neuron-derived Thsd7a is essential for zebrafish vascular development via the Notch-dll4 signaling pathway. *J. Biomed. Sci.* 2016, 23, 59.
32. Novel Nephrological Markers: Anti-PLA2R, anti-THSD7A and Uromodulin. Available online: (accessed on June 2016).
33. Kemp, W.L.; Burns, D.K.; Brown, T.G. Pathology of the Kidney and Bladder. In *Pathology: The Big Picture*; McGraw-Hill Medical: New York, NY, USA, 2008.
34. Thompson, A.; Cattran, D.C.; Blank, M. Complete and partial remission as surrogate end points in membranous nephropathy. *J. Am. Soc. Nephrol.* 2015, 2930–2937.
35. Barbour, S.; Reich, H. Short-term complication of membranous nephropathy. *Contrib. Nephrol.* 2013, 143–151.
36. Ponticelli, C.; Passerini, P. A randomized pilot trial comparing methylprednisolone plus a cytotoxic agent versus synthetic adrenocorticotrophic hormone in idiopathic membranous nephropathy. *Am. J. Kidney* 2006, 47, 233–240.
37. Nachman, P.H.; Jennette, J.C. Primary glomerular disease. In *Brenner and Rector's the Kidney*, 9th ed.; Elsevier: London, UK, 2012; pp. 1100–1191.
38. 5 rd Report of the Malaysian Registry of Renal Biopsy. Available online: (accessed on June 2012).
39. Ren, S.; Wu, C.; Zhang, Y.; Wang, A.Y.; Li, G.; Wang, L.; Hong, D. An update on clinical significance of use of THSD7A in diagnosing idiopathic membranous nephropathy: A systematic review and meta-analysis of THSD7A in IMN. *Ren. Fail.* 2018, 40, 306–313.
40. Guerry, M.J.; Vanhille, P.; Ronco, P. Serum anti-PLA2R antibodies may be present before clinical manifestations of membranous nephropathy. *Kidney Int.* 2016, 89, 1399.
41. Stanescu, H.C.; Arcos-Burgos, M.; Medlar, A.; Bockenhauer, D.; Kottgen, A.; Ragomirescu, L. Risk HLA-DQA1 and PLA2R1 alleles in idiopathic membranous nephropathy. *N. Engl. J. Med.* 2011, 364, 616–626.
42. Hladunewich, M.A.; Troyanov, S.; Calafati, J. The natural history of the non-nephrotic membranous nephropathy patient. *Clin. J. Am. Soc. Nephrol.* 2009, 4, 1417–1422.
43. Stehlé, T.; Joly, D.; Vanhille, P.; Boffa, J.J.; Rémy, P.; Mesnard, L.; Hoffmann, M.; Grimbert, P.; Choukroun, G.; Vrtovsnik, F.; et al. Clinicopathological study of glomerular diseases associated with sarcoidosis: A multicenter study. *Orphanet. J. Rare. Dis.* 2013, 8, 65.
44. Stehlé, T.; Audard, V.; Ronco, P.; Debiec, H. Phospholipase A2 receptor and sarcoidosis-associated membranous nephropathy. *Nephrol. Dial. Transplant.* 2015, 30, 1047–1050.
45. Iannuzzi, M.C.; Rybicki, B.A. Sarcoidosis. *N. Engl. J. Med.* 2007, 357, 2153–2165.
46. Debiec, H.; Ronco, P. Immunopathogenesis of membranous nephropathy: An update. *Semin. Immunopathol.* 2014, 36, 381–397.
47. Xie, Q.; Li, Y.; Xue, J.; Xiong, Z.; Wang, L.; Sun, Z.; Ren, Y.; Zhu, X.; Hao, C.M. Renal Phospholipase A2 Receptor in Hepatitis B Virus-Associated Membranous Nephropathy. *Am. J. Nephrol.* 2015, 41, 345–353.
48. Sasaki, Y.; Nagai, Y.; Mikami, T.; Akasaka, Y.; Shibuya, K.; Urita, Y. Anti-phospholipase A2 receptor antibody positive hepatitis B virus-associated membranous nephropathy remitted with entecavir after relapse with lamivudine. *J. Nephrothol.* 2018, 7, 93–97.
49. Xu, X.; Zhu, X.; Yuan, S.; Jiang, W.; Xia, Y.; Liu, H.; Li, J.; Sun, L.; Peng, Y.; Liu, F. Role of M-Type phospholipase A2 receptor and its antibody in hepatitis B virus-Associated membranous nephropathy. *J. Cent. South. Univ. Med. Sci.* 2016, 41, 1064–1068.
50. Tomas, N.M. Autoantibodies against thrombospondin type 1 domain-containing 7A induce membranous nephropathy. *J. Clin. Investig.* 2016, 126, 2519–2532.
51. Hoxha, E.; Wiech, T.; Stahl, P.R. A mechanism for cancer-associated membranous nephropathy. *N. Engl. J. Med.* 2016, 374, 1995–1996.
52. Hoxha, E.; Beck, L.H.; Wiech, T. An indirect immunofluorescence method facilitates detection of thrombospondin type 1 domain-containing 7A-specific antibodies in membranous nephropathy. *J. Am. Soc. Nephrol.* 2016, 28, 520–531.
53. Xian, L.; Dong, D.; Luo, J.; Zhuo, L.; Li, K.; Zhang, P.; Wang, W.; Xu, Y.; Xu, G.; Wang, L.; et al. Expression of THSD7A in neoplasm tissues and its relationship with proteinuria. *BMC Nephrol.* 2019, 20, 1–6.

54. Quintana, L.F.; Miguel, B.; Miguel, S.; Perez, N.S.; Lopez-Hoyos, M.; Patricia, V.; Emilio, R.; Odette, V.; Guadalupe, E.; Fritz, D.; et al. Antiphospholipase A2 antibody predict the risk of post transplantation recurrence of membranous nephropathy. *Transplantation* 2015, 99, 1709–1714.
55. Gupta, G.; Fattah, H.; Ayalon, R.; Kidd, J.; Gehr, T.; Quintana, L.F. Pretransplant phospholipase A2 receptor autoantibody concentration is associated with clinically significant recurrence of membranous nephropathy post-kidney transplantation. *Clin. Transpl.* 2016, 30, 461–469.
56. Leon, J.; Pérez-Sáez, M.J.; Batal, I.; Beck, L.H.; Rennke, H.G.; Canaud, G.; Legendre, C.; Pascual, J.; Riella, L.V. Membranous Nephropathy Post-Transplantation. *Transplantation* 2019, 103, 1.
57. Debiec, H.; Lefeu, F.; Kemper, M.J.; Niaudet, P.; Deschênes, G.; Remuzzi, G.; Ulinski, T.; Ronco, P. Early-childhood membranous nephropathy due to cationic bovine serum albumin. *N. Engl. J. Med.* 2011, 364, 2101–2110.
58. Tomas, N.M.; Beck, L.H.; Meyer-Schwesinger, C.; Seitz-Polski, B.; Ma, H.; Zahner, G.; Dolla, G.; Hoxha, E.; Helmchen, U.; Dabert-Gay, A.-S.; et al. Thrombospondin Type-1 Domain-Containing 7A in Idiopathic Membranous Nephropathy. *N. Engl. J. Med.* 2014, 371, 2277–2287.
59. Wai, H.; Lim, M.S.G.W. Recurrent and de novo glomerulonephritis after kidney transplantation. *Core Concepts Ren. Transplant.* 2019, 10, 211–231.

Retrieved from <https://encyclopedia.pub/entry/history/show/27909>